

History of previous orthodontic treatment with relapse of anterior crowding. Orchestrate aligner therapy to relieve anterior crowding and decrease overbite. Mild lingual root torque applied on upper canines presenting with labial root prominence and recession.



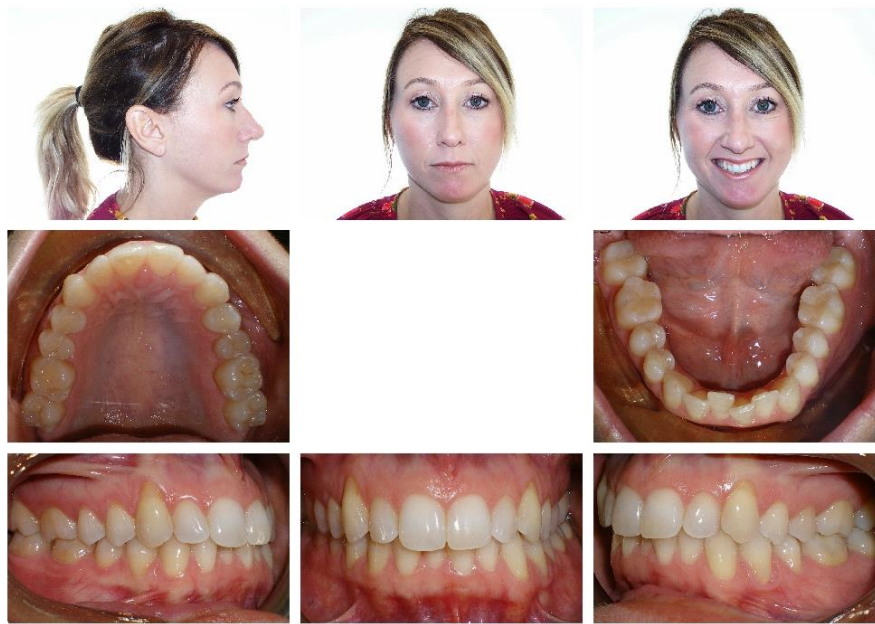

OK



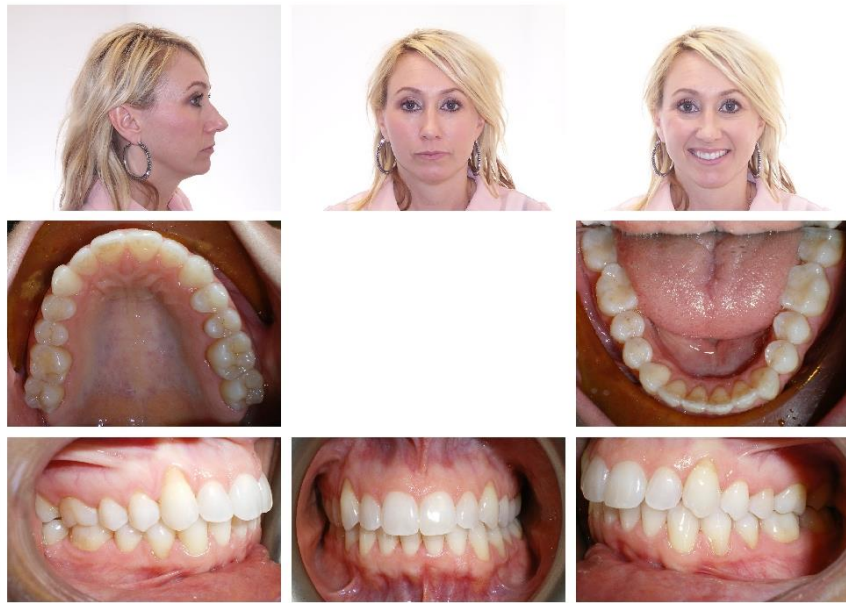

S